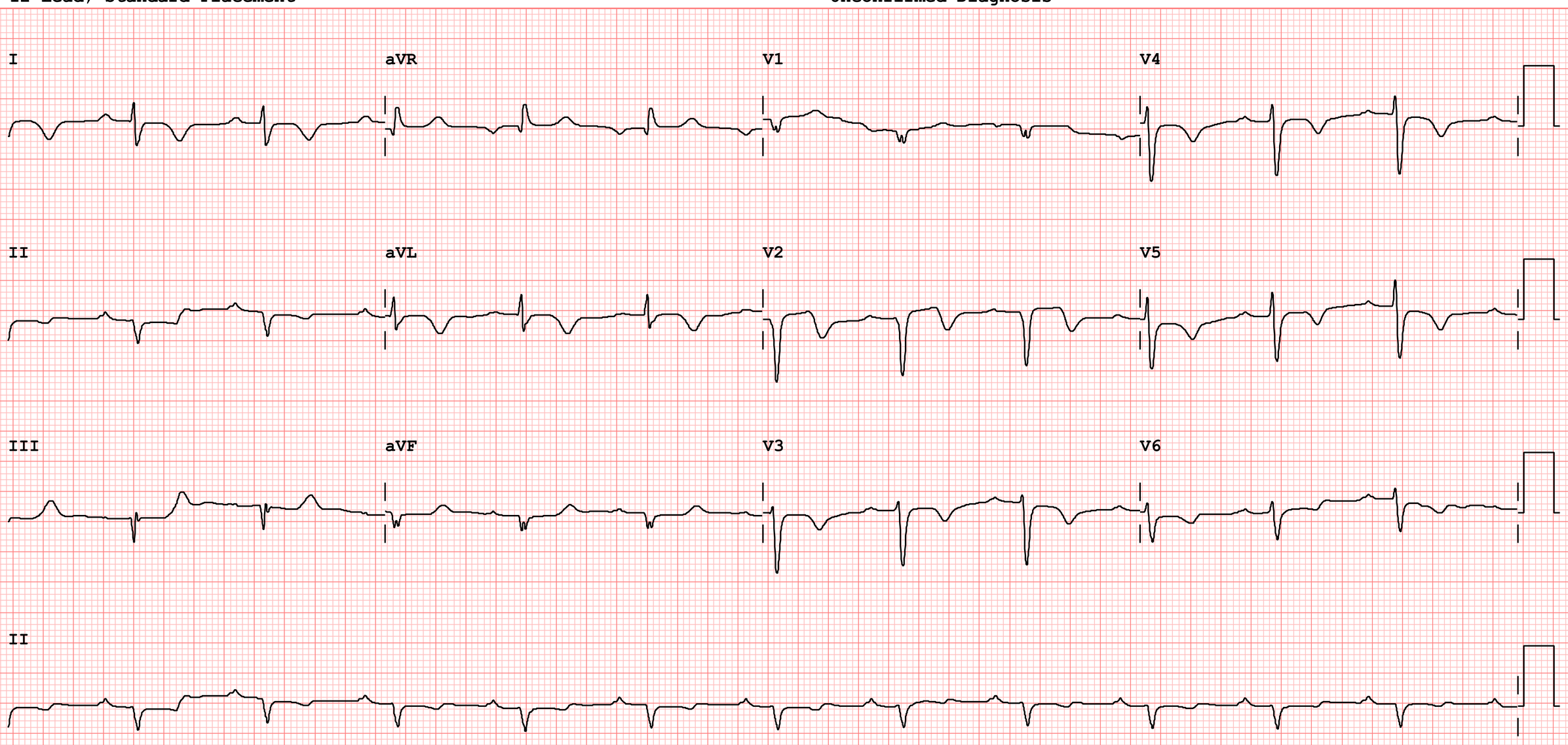
SK QUALELULLAH 27/08/2022 11:43:57

46 Years Male SRINIVASA HEART CENTRE,HNK,WGL.

Rate	73	. SINUS RHYTHM.....normal P axis, V-rate 50- 99
RR	822	. PROLONGED PR INTERVAL.....PR >210, V-rate 50- 90
PR	213	. INFERIOR INFARCT, OLD.....Q >35mS, II III aVF
QRSD	101	. ANTEROSEPTAL INFARCT, AGE INDETERMINATE.....Q >35mS, T neg, V1-V2
QT	431	. BASELINE WANDER IN LEAD(S) V1
QTcB	475	
QTcF	460	
--AXIS--		
P	24	
QRS	245	
T	154	

- ABNORMAL ECG -

12 Lead; Standard Placement Unconfirmed Diagnosis



Device: Speed: 25 mm/sec Limb: 10 mm/mV Chest: 10.0 mm/mV F 60~ 0.15-150 Hz 100B CL P?